



CardioRisk Laboratories

At the Heart of Good Health

♥ DETECT
♥ ASSESS
♥ PREVENT

CARDIORISK AAA SCREENING

Patient Name: ROY, NATASHA Date: 03-26-2025

DOB: 03/12/1995 Sex: F

Referring Provider: AMY BASS

Vascular Technician: TIFANY DOUGLAS

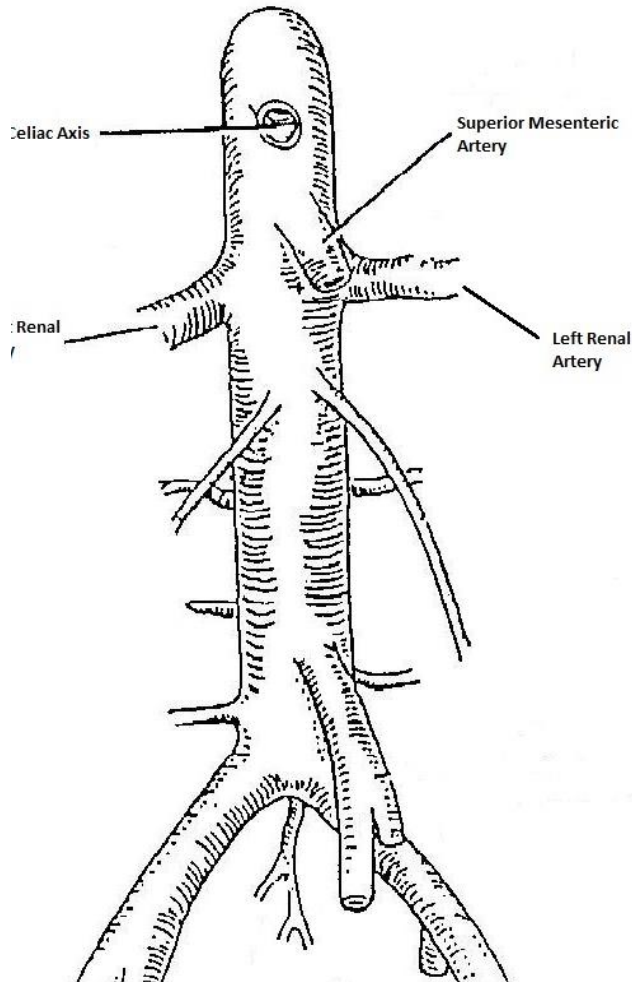

Aorta Prox

1.1 cm Trans X 1.1 cm AP

Aorta Mid

1.1 cm Trans X 1.1 cm AP

Aorta Distal

1.0 cm Trans X 1.0 cm AP

Comments: No Abdominal Aortic Dilatation / Aneurysm was identified in the submitted images. No plaque was identified in the submitted images.

Early Detection of Cardio-Vascular Disease..."before it's too late"



